

**FIG. 1**

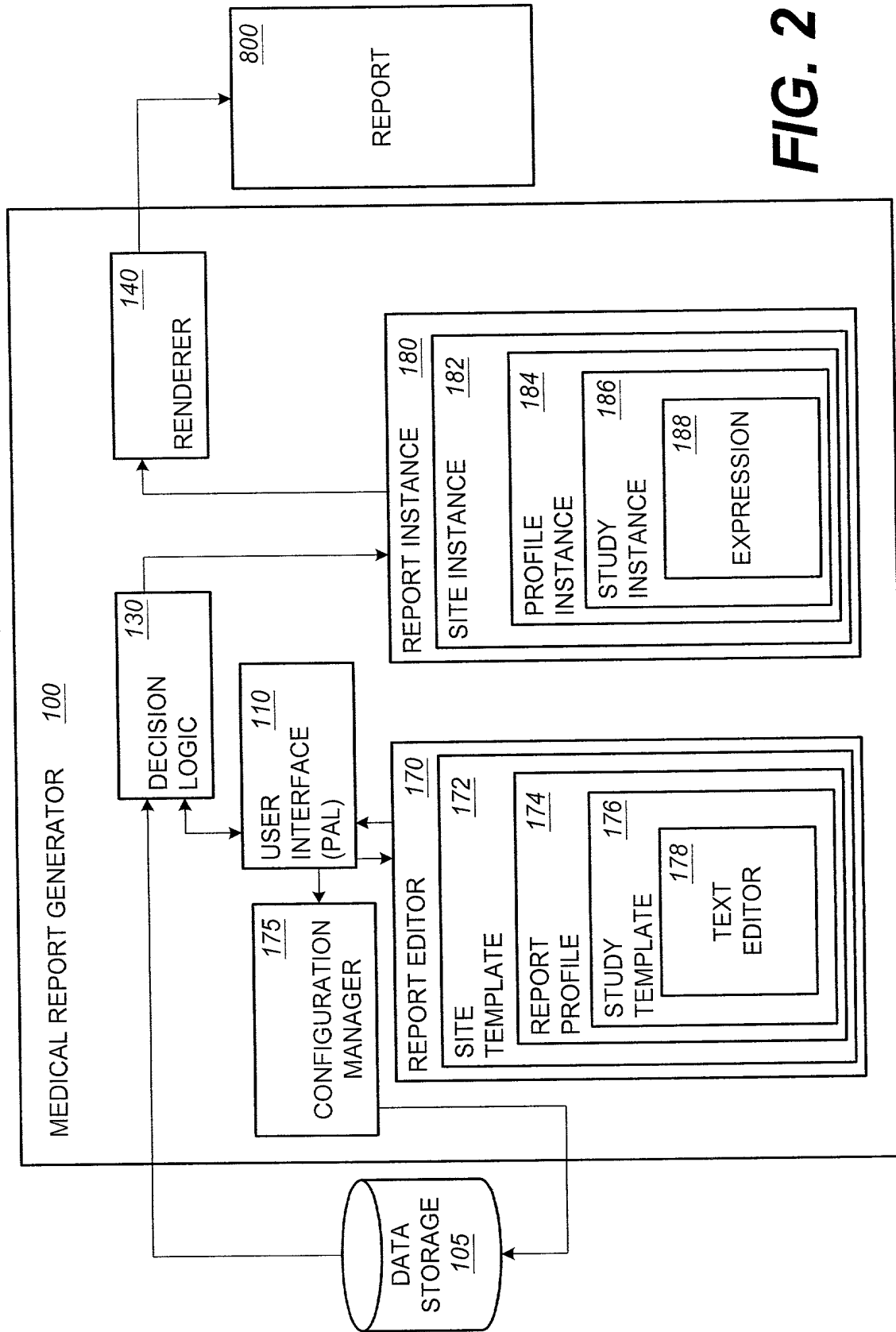

FIG. 2

105

SRL DATABASE			
FINDING ID	LANGUAGE CODE	SET NO.	TEXT
034	EN	001	This is a good ...
346	DE	004	Diese gut studie ...
367	FR	033	Voici bon etudier ...
485	FR	034	Coeur etendu ...
958	IT	054	Questo buono ...
345	HI	022	Aritya rambha ...
475	HR	201	Rjecinka mozete ...
•	•	•	•
•	•	•	•
•	•	•	•

FIG. 3



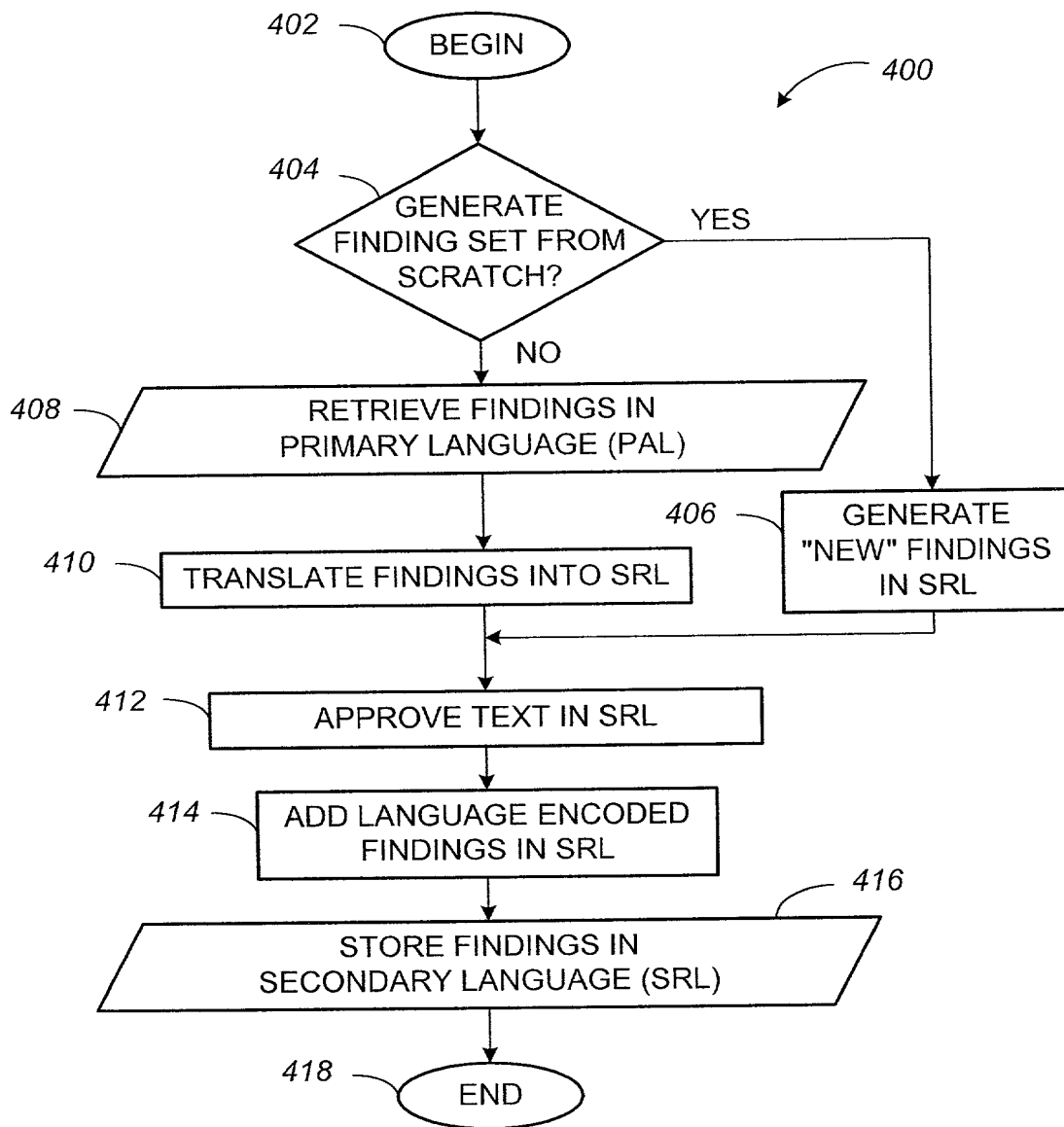

**FIG. 4**



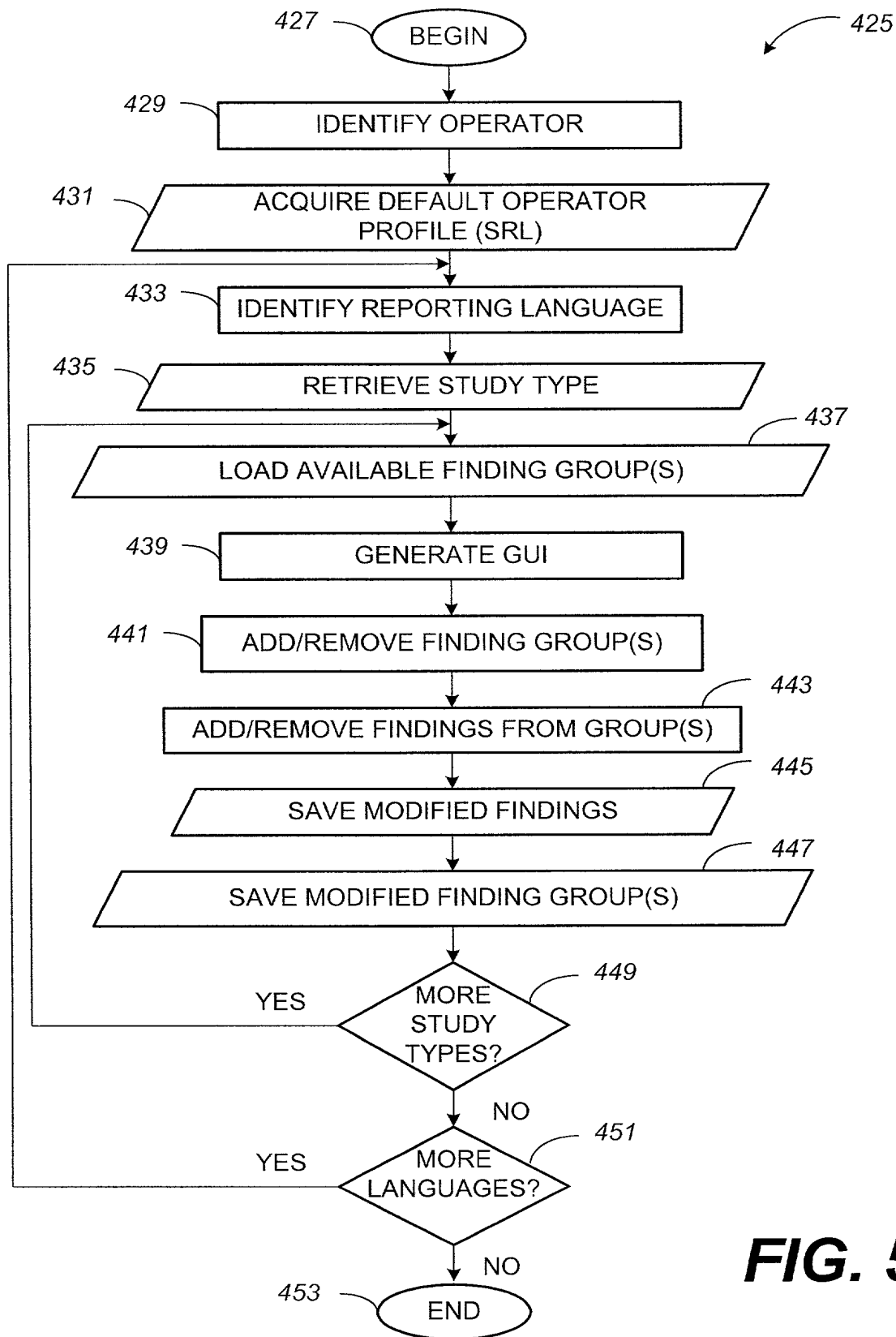

**FIG. 5**



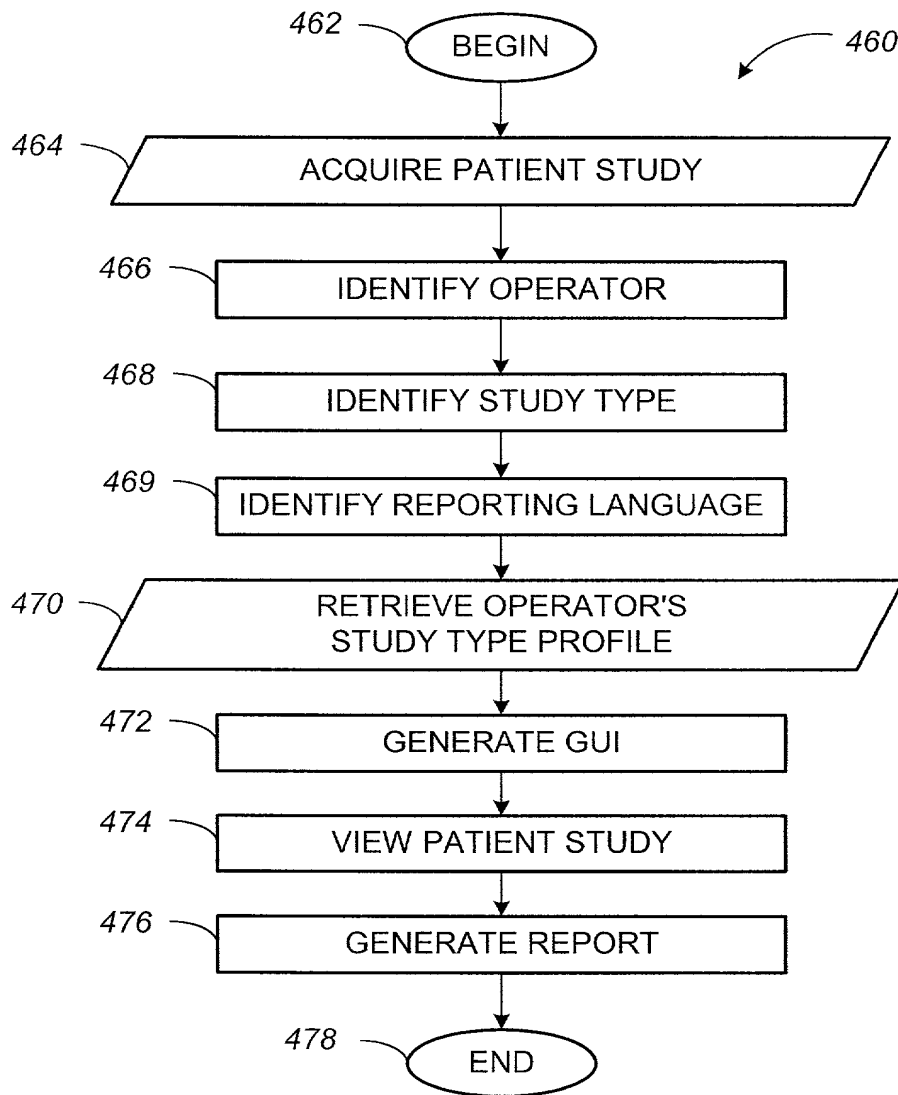

**FIG. 6**

**MEDICAL REPORT CONFIGURATION MANAGER**

Finding Codes   Reporting Profiles   Attributes   Other Settings   User Info   DICOM Editor

630 Load   631 Save   Language: 632 French 633   Load 634

**Finding Groups**  
 Structure VT  
 Taille/forme VG  
 Thrombus VG/CIV  
 Epaisseur pariTtale VG  
 Fonction VG  
 CinTique pariTtale VG  
 Taille/masses VD  
 Fonction VD  
 Epaisseur pariTtale VD  
 Oreillette gauche

**Findings**

Scheme	Code	Menu Text	Report Text
AgilentB00	A0-0001	Aorte de calibre	
AgilentB00	A0-0002	Aorte de gros	
AgilentB00	A0-0003	Aorte de petite	
AgilentB00	A0-0004	Aorte grOle	
AgilentB00	A0-0005	Portion horizon	
AgilentB00	A0-0006	Portion distale	
AgilentB00	A0-0007	Isthme aortiqu	
AgilentB00	A0-0008	Pas de signe	

635 Report Text   636   637   640   642   643   530 OK   532 Cancel   534

**FIG 7A**

**FIG. 7A**

705



**FIG. 8A**

800

**GENERAL MEDICAL CENTER**  
**ECHOCARDIOGRAPHIC DIAGNOSTIC REPORT**

ID INFO: Patient Name HEIGHT: 72 in. WEIGHT: 221 lbs.  
DOB: 7/27/52 RATE: 84 bpm BP: 150/87 mmHg  
Age 54 Study Date: 01/01/2001

Study Type: TRANSTHORACIC ECHOCARDIOGRAM.

**Summary:**

Left Ventricle: The left ventricle is normal in size. There is no thrombus. The left ventricular ejection fraction is normal. The left ventricular wall motion is normal.

ED

# SAV

**CLE**

PRINT

FA.

849

851

853

855

857



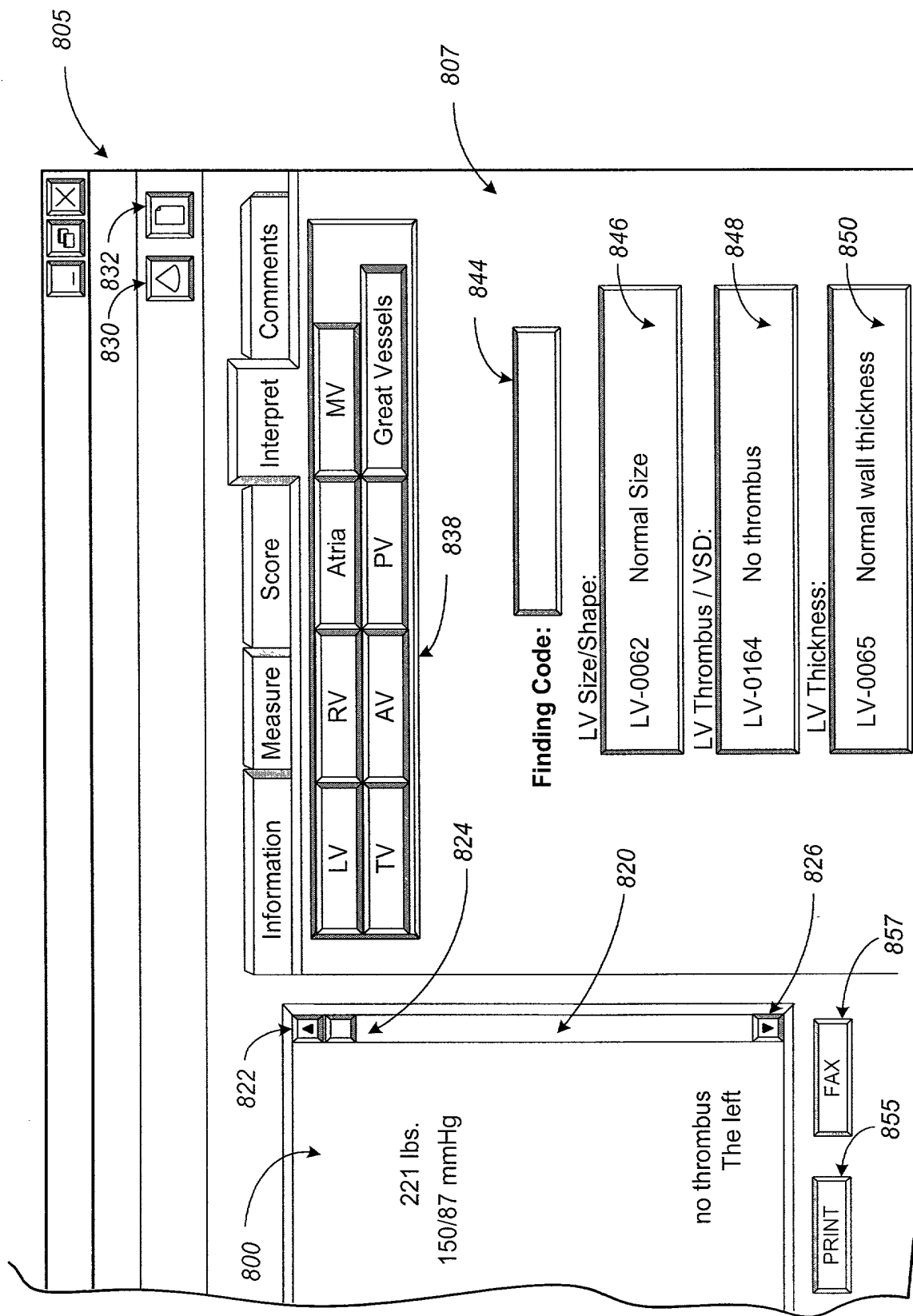

**FIG. 8B**

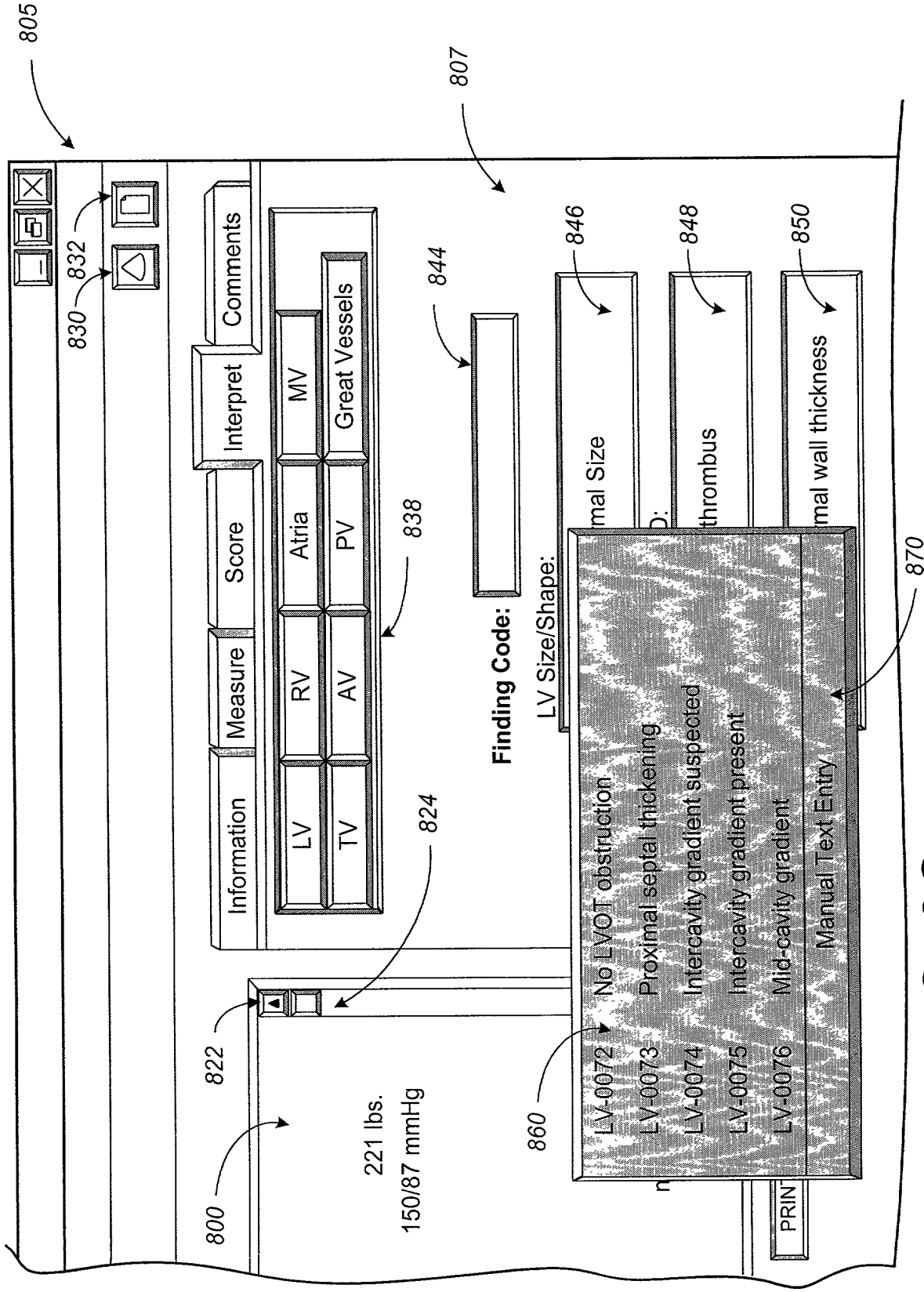

FIG. 8C

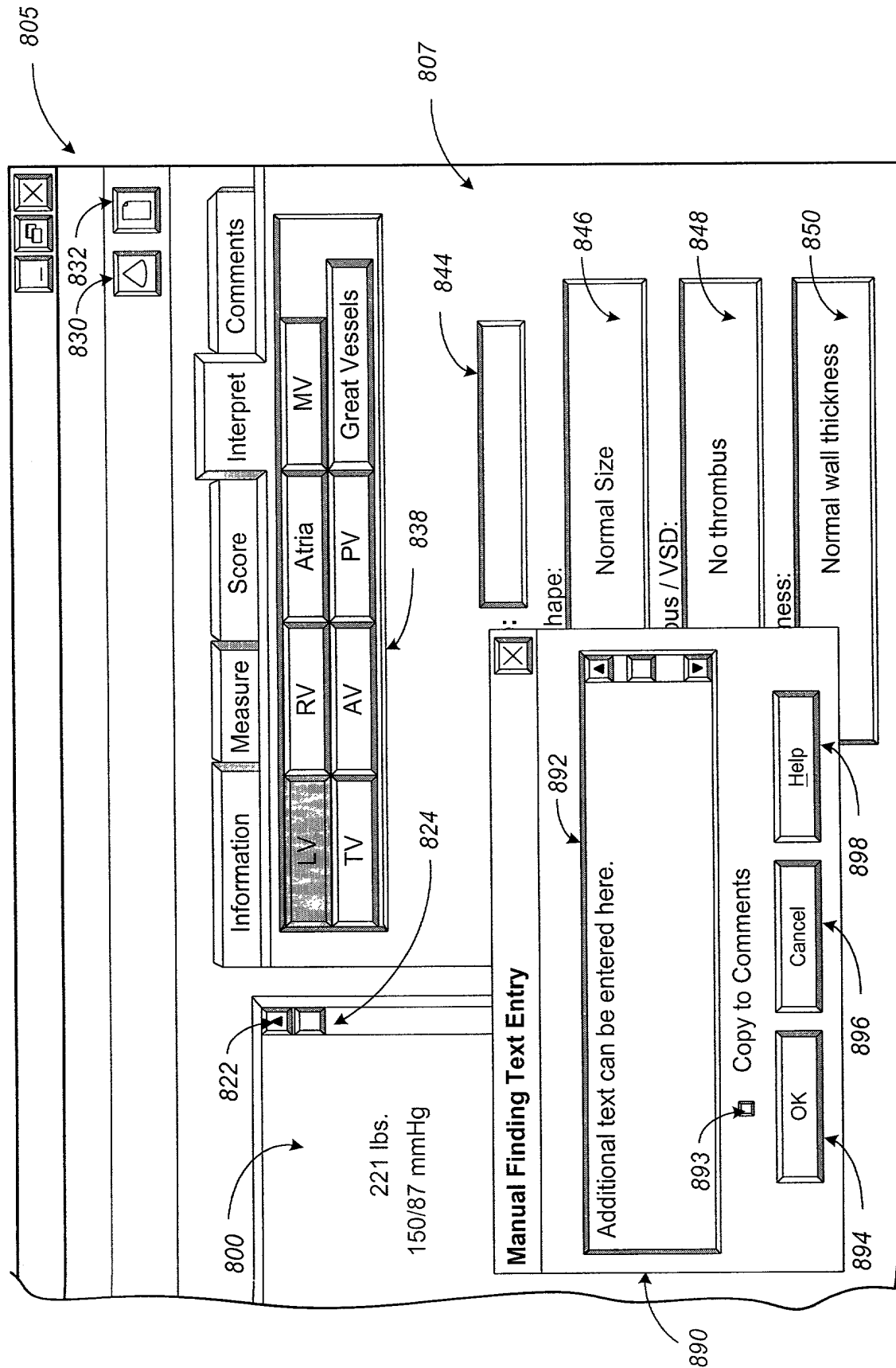

FIG. 8D